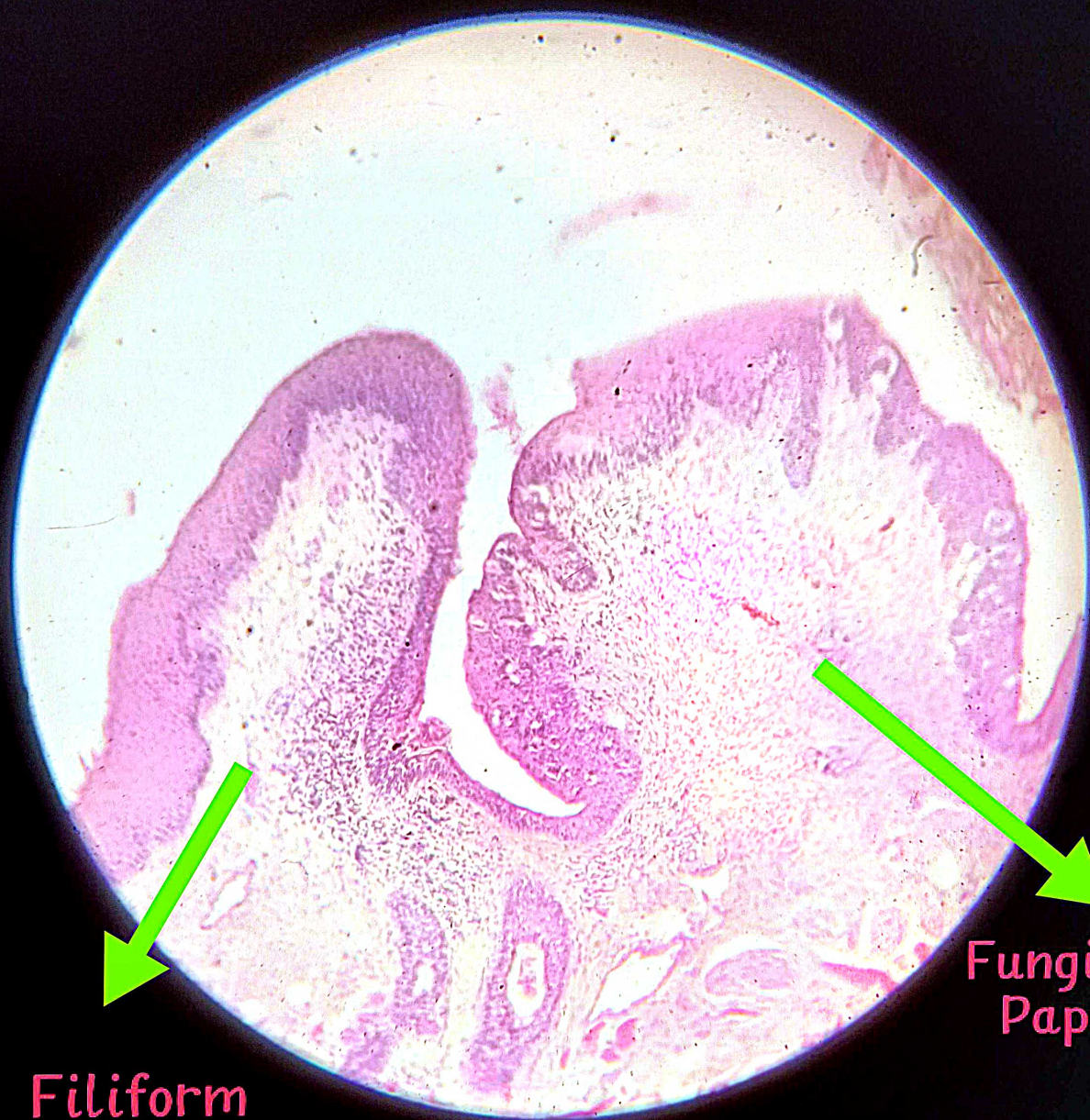
Filiform
Papilla

Fungiform
Papilla

Tongue



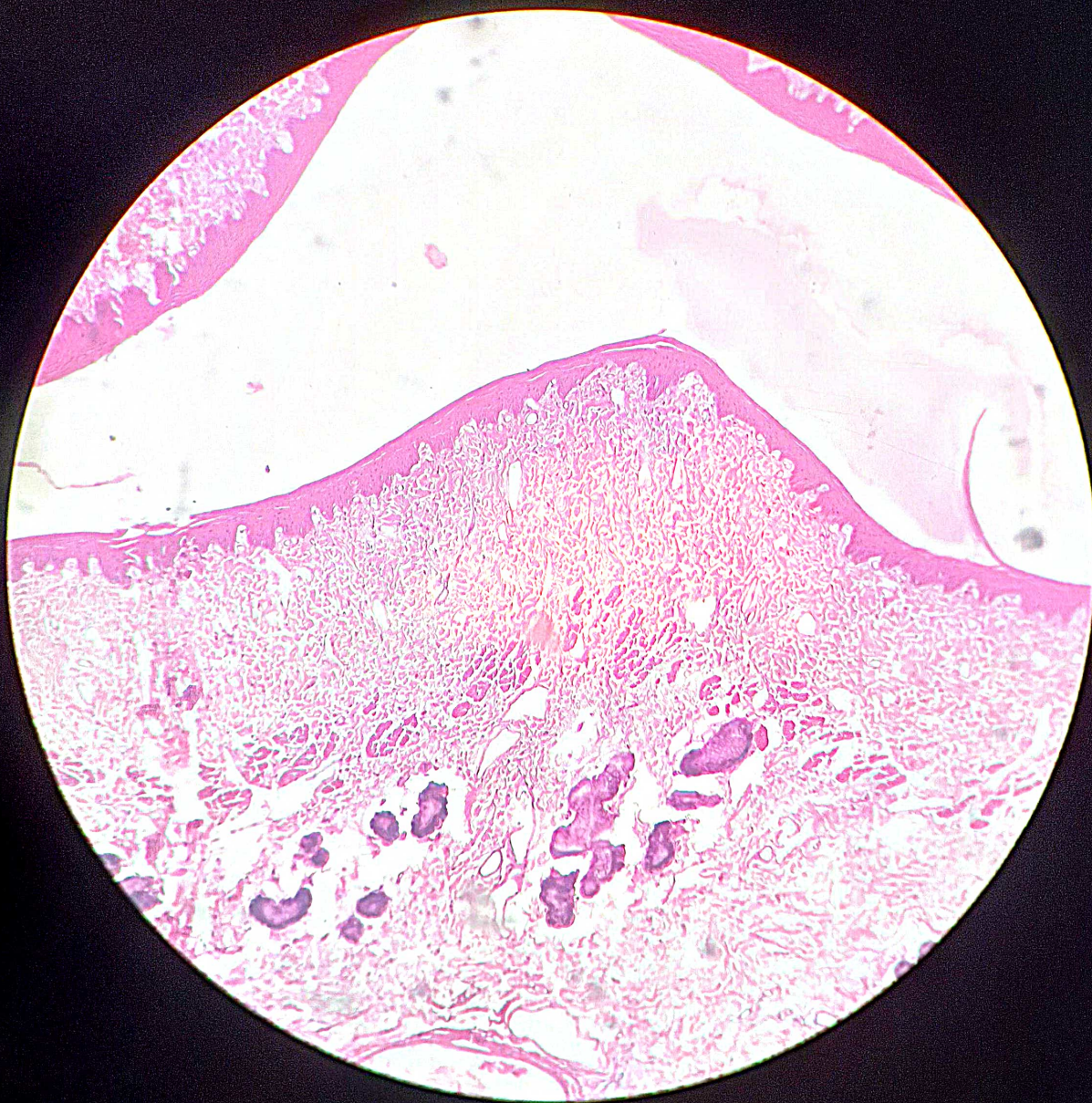

Oesophagus



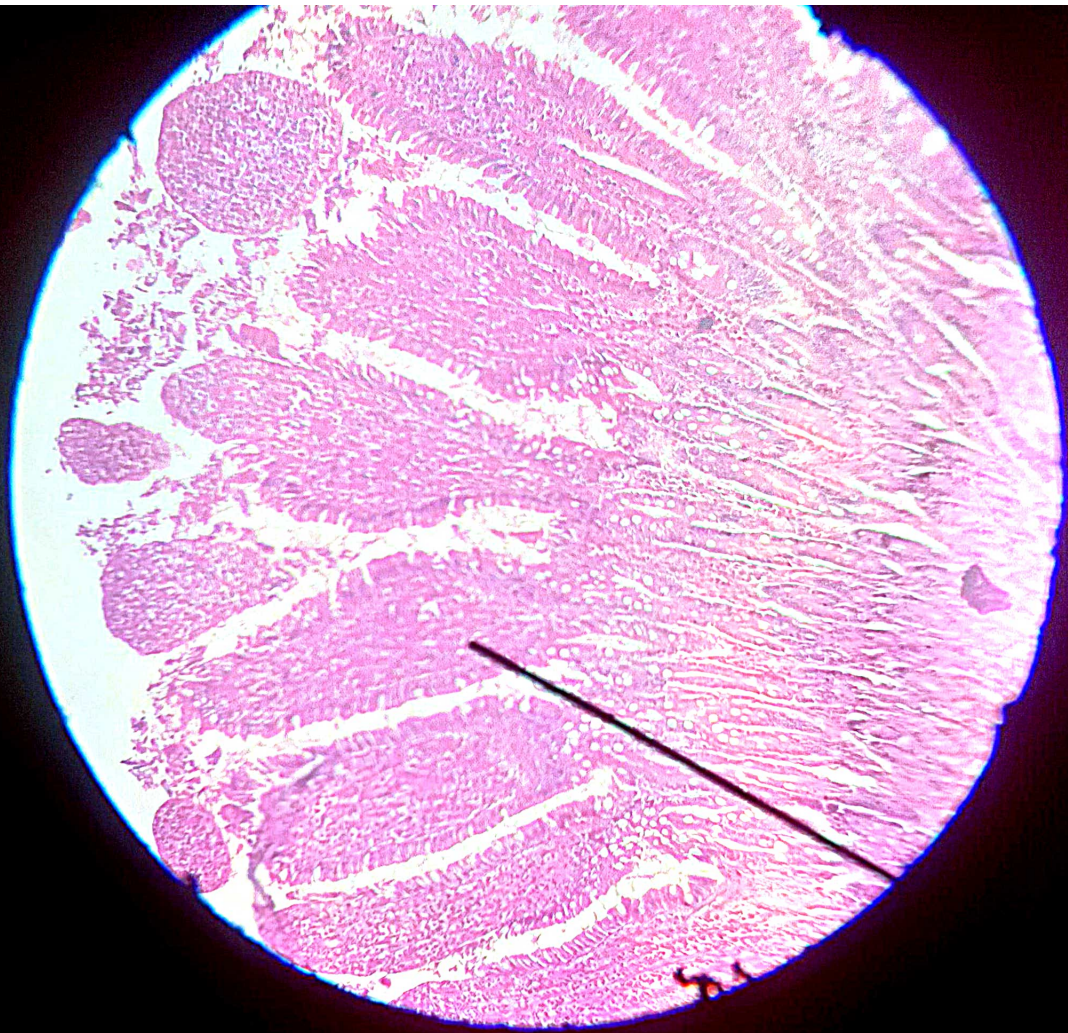

Jejunum



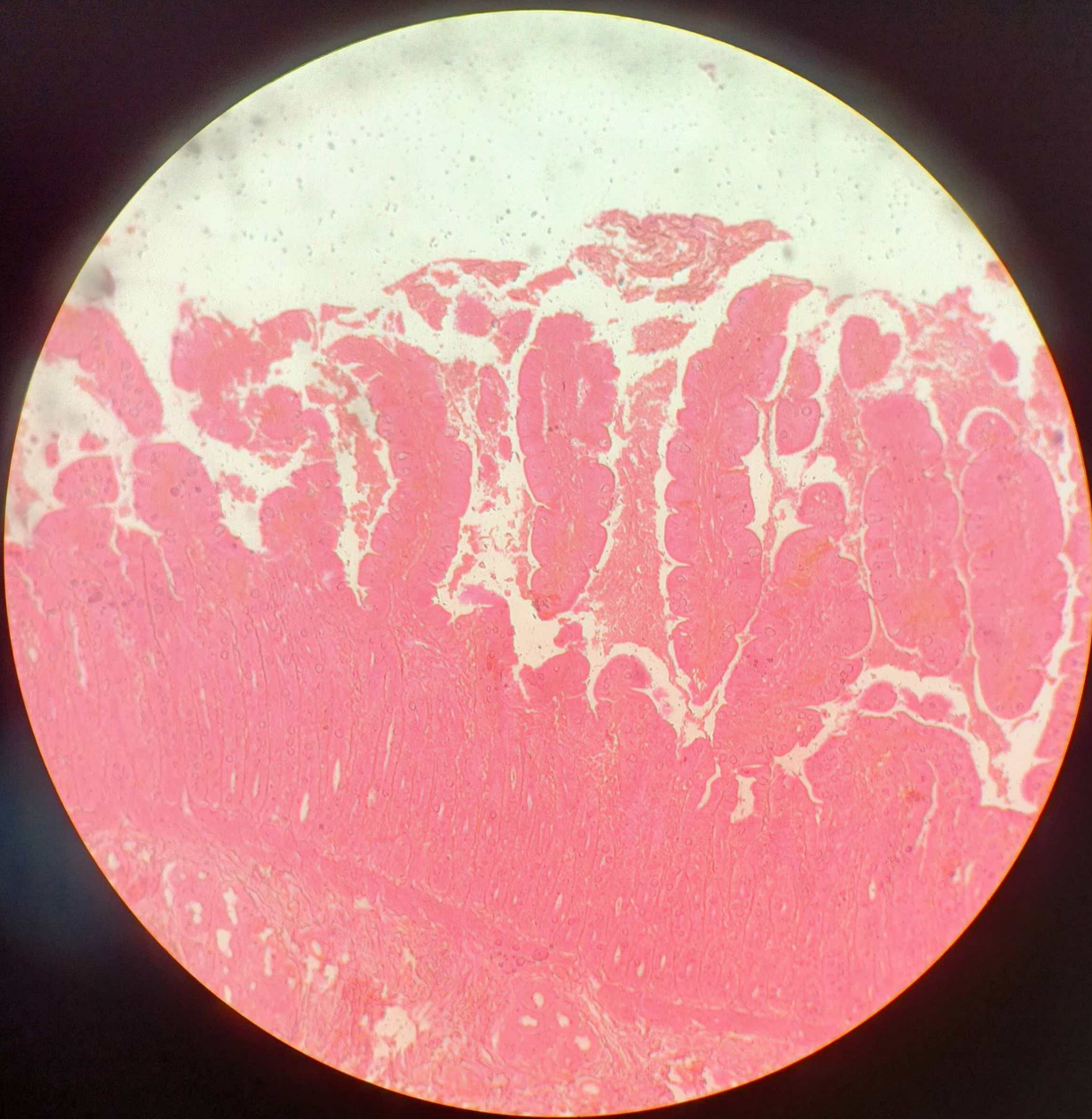

Duodenum



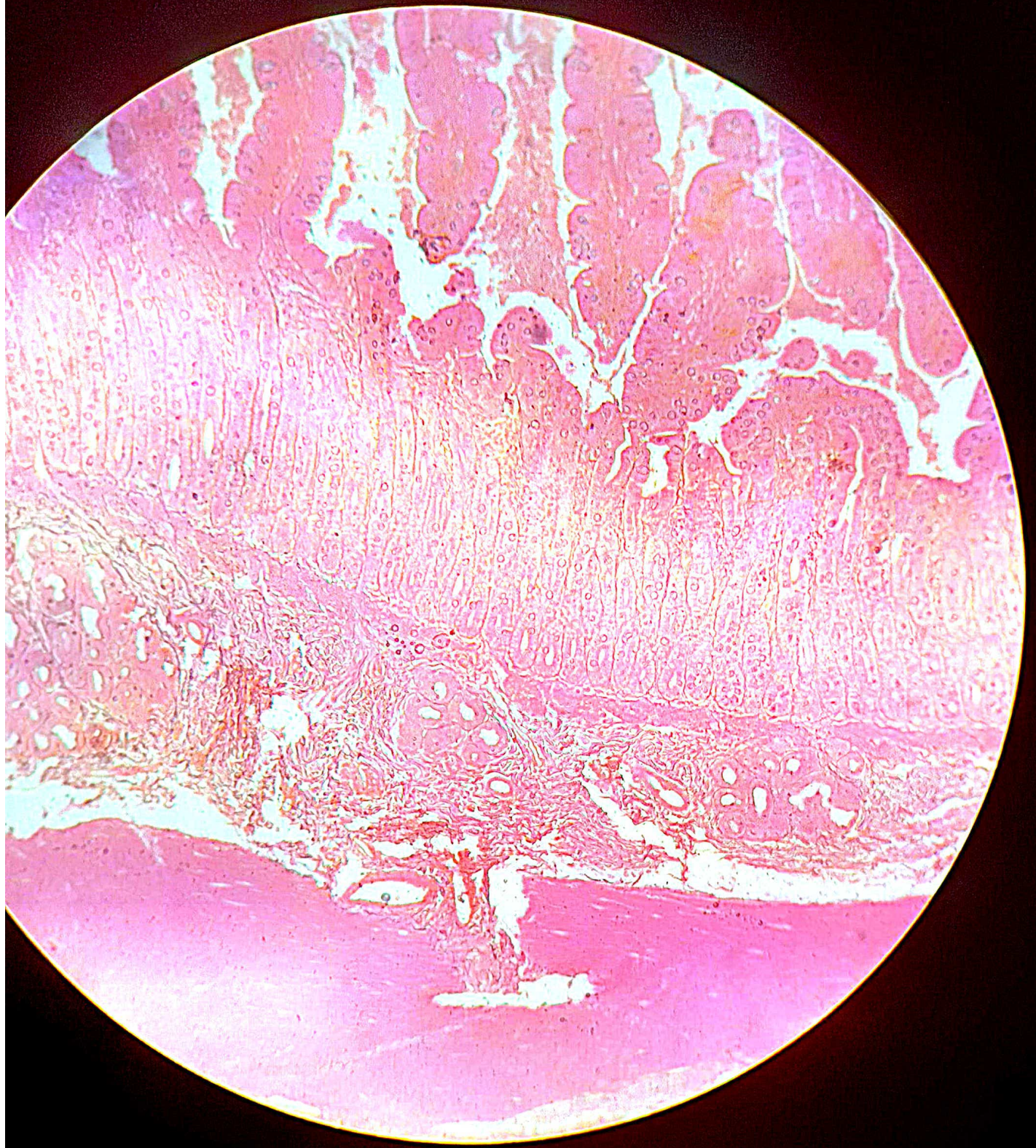

Duodenum



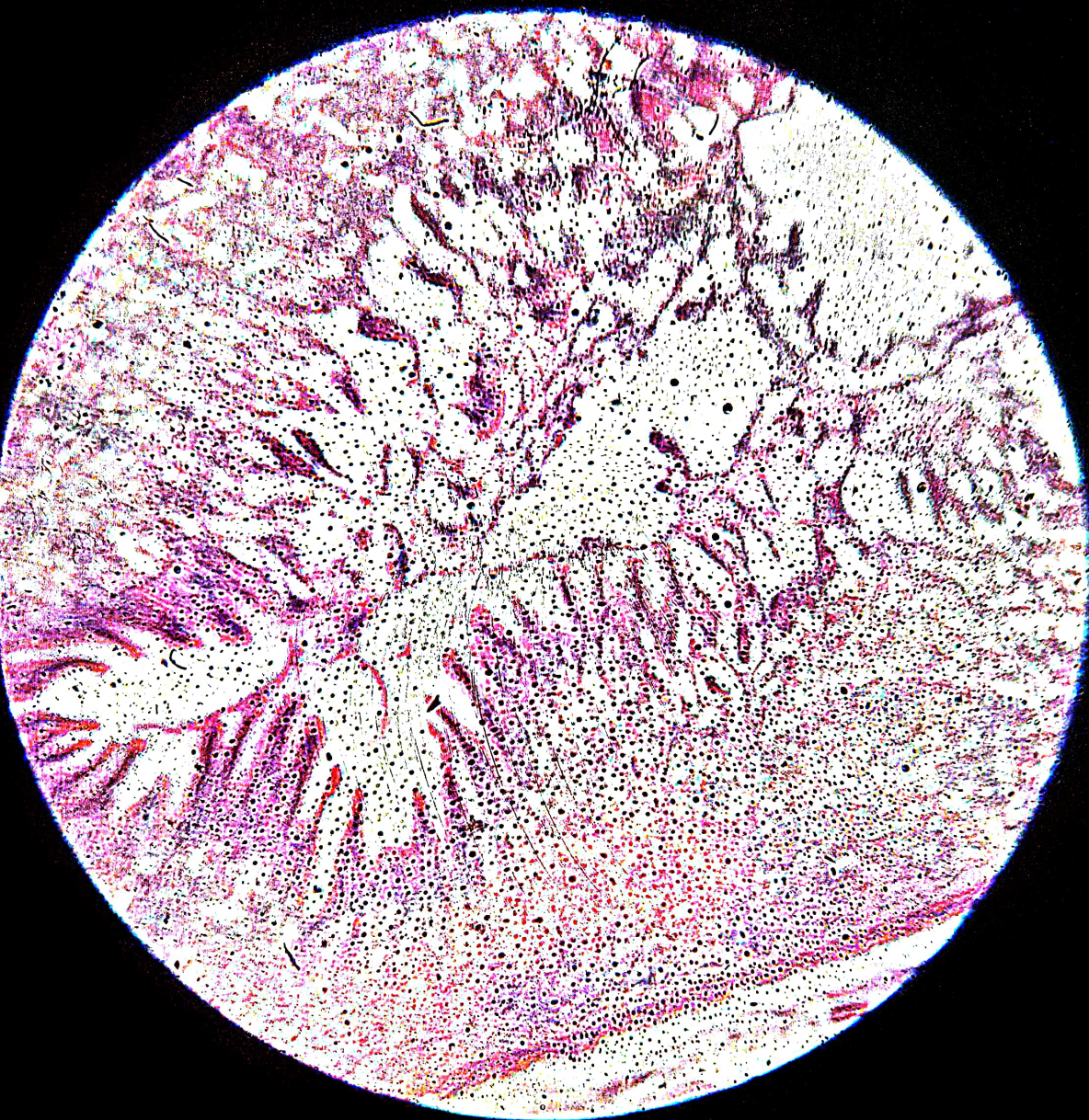

Fundus - Stomach



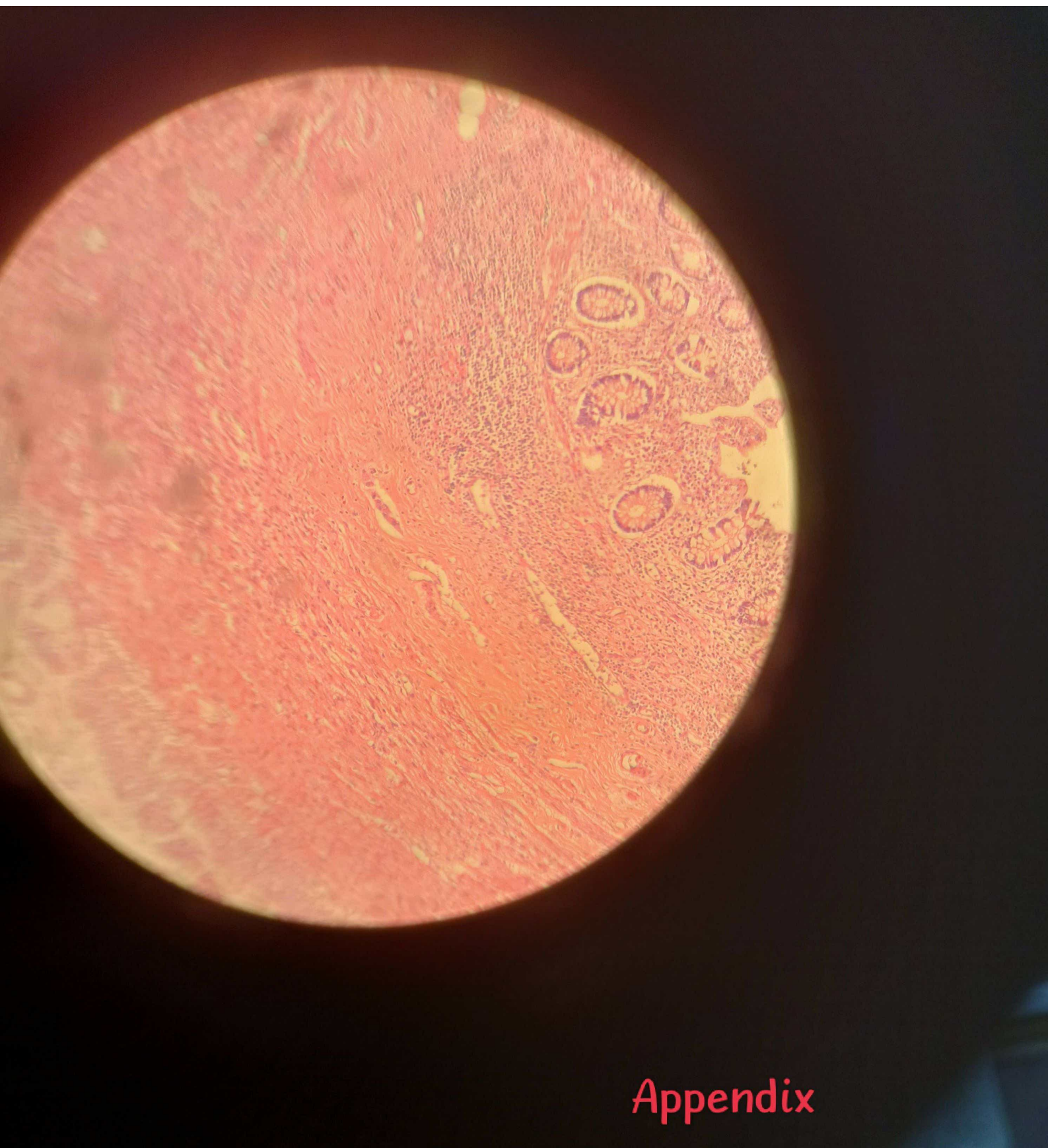

Appendix



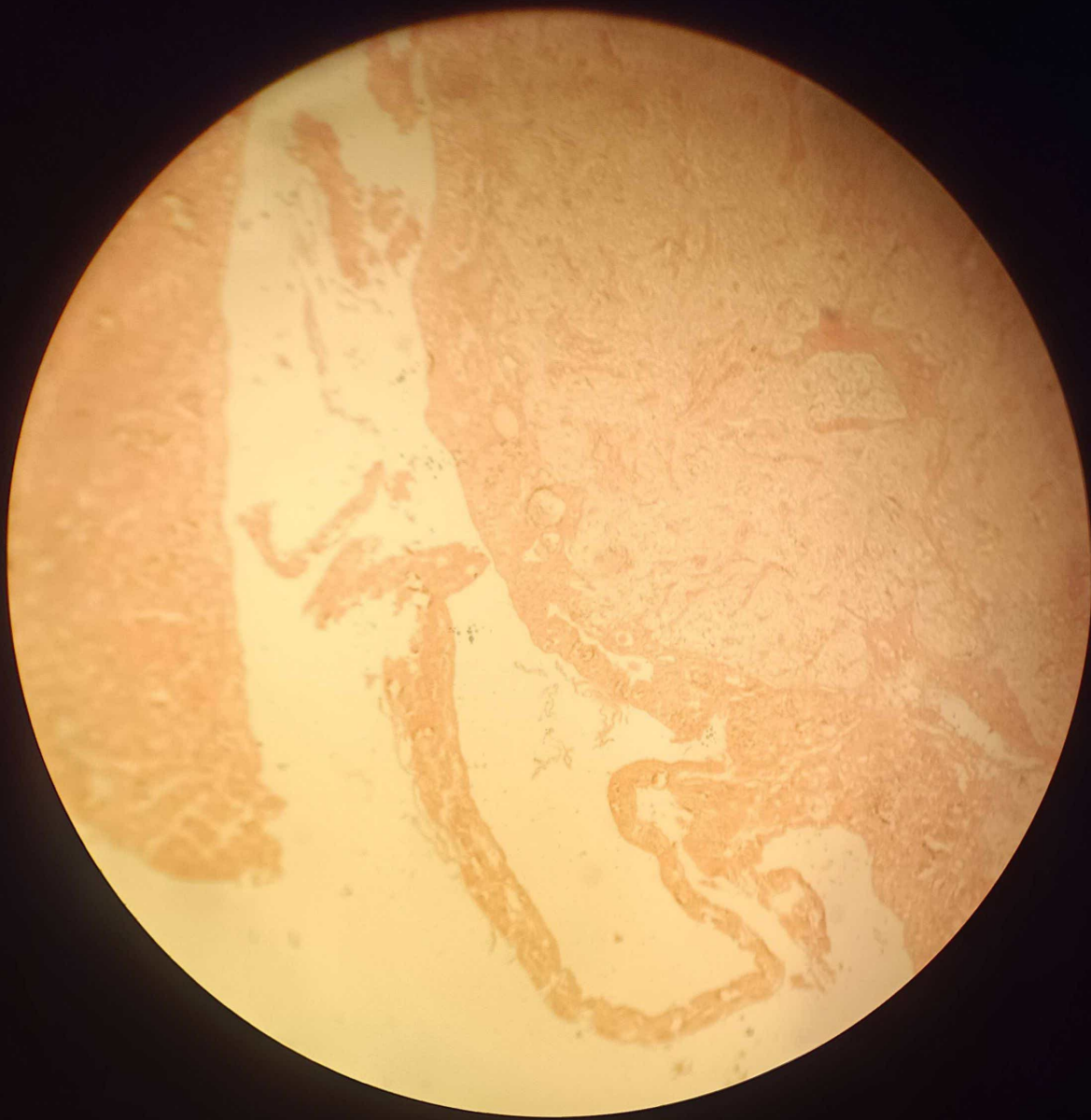

Pituitary

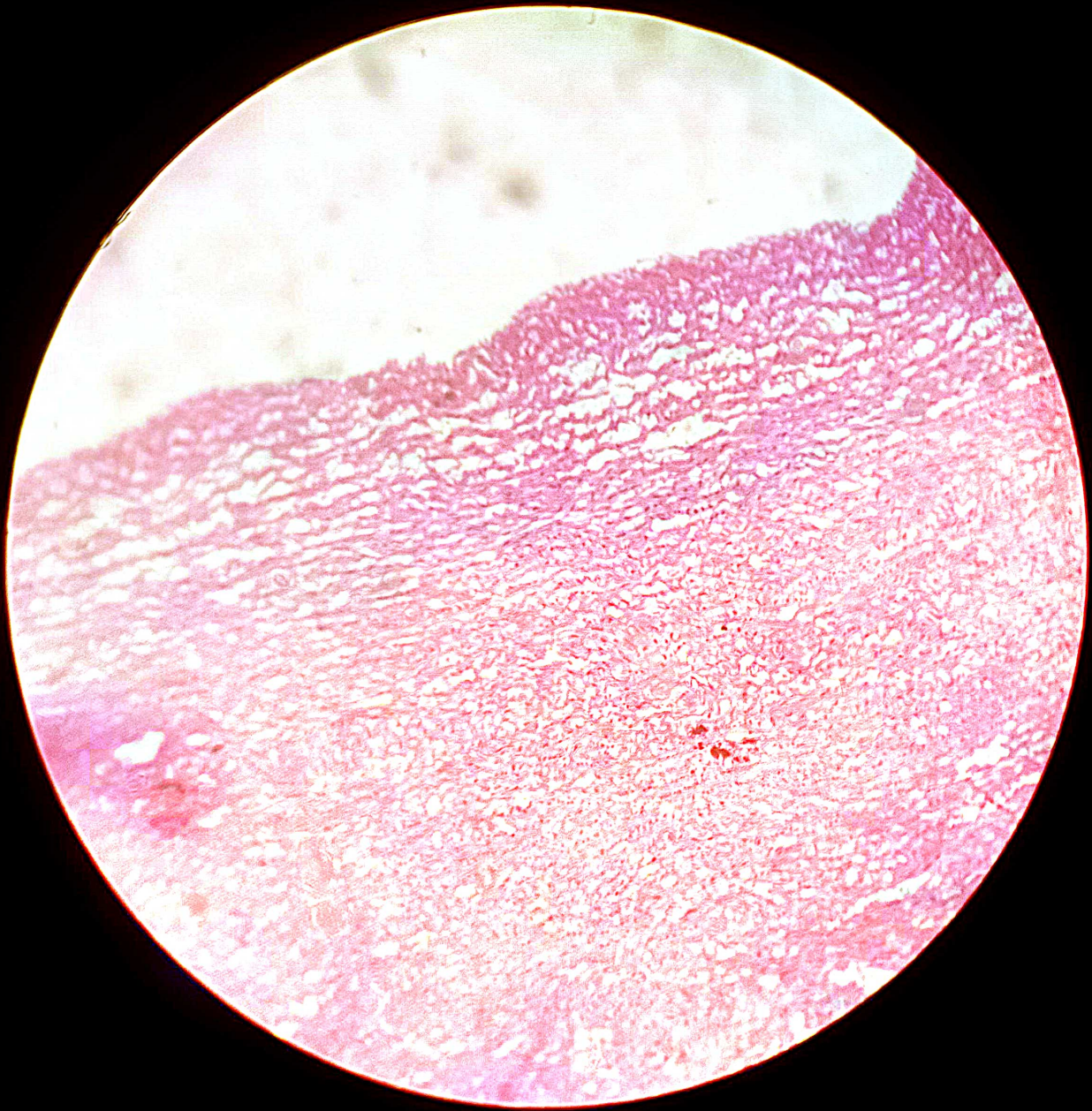

Elastic Artery

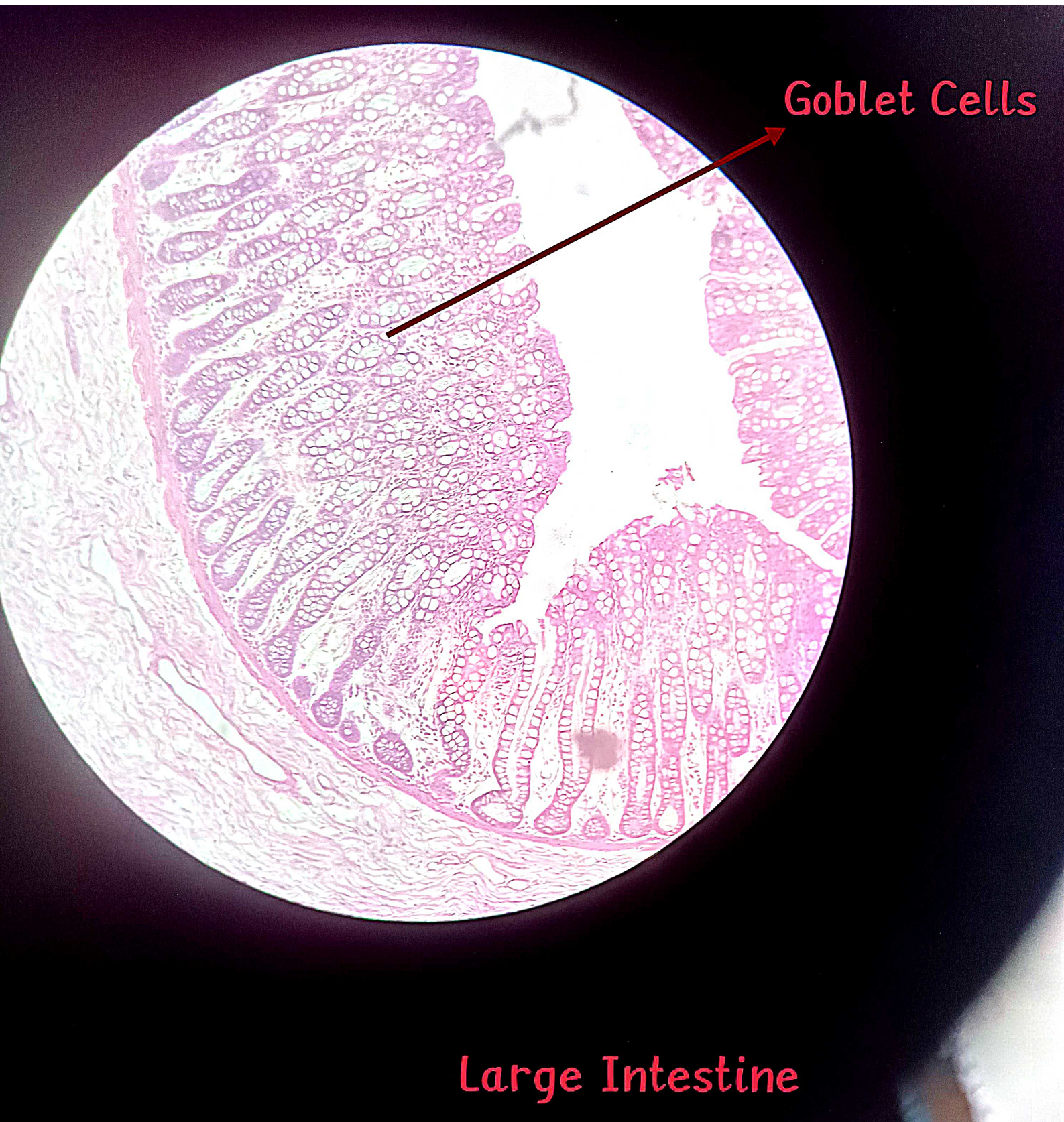

Goblet Cells

Large Intestine



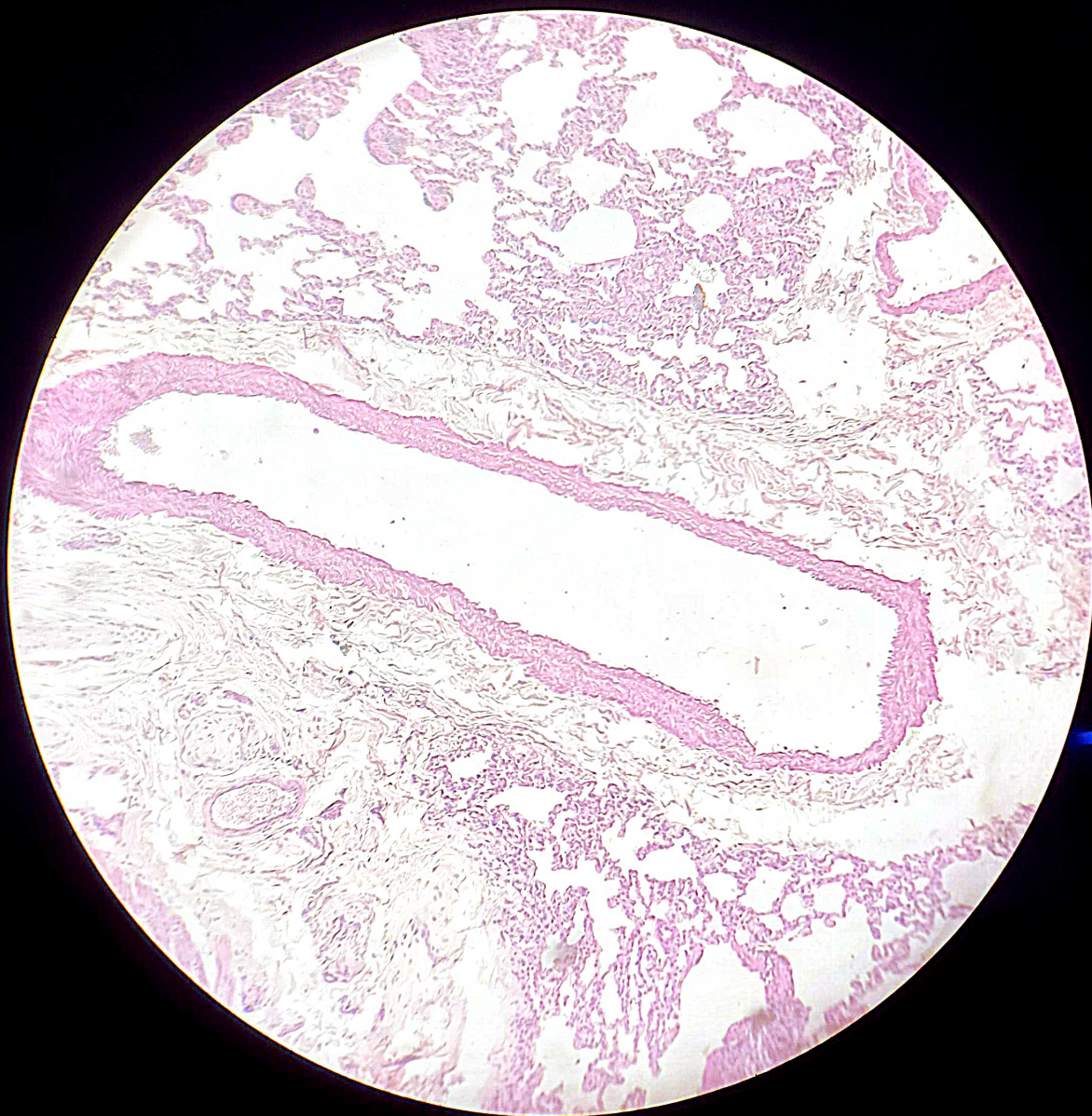

Lung



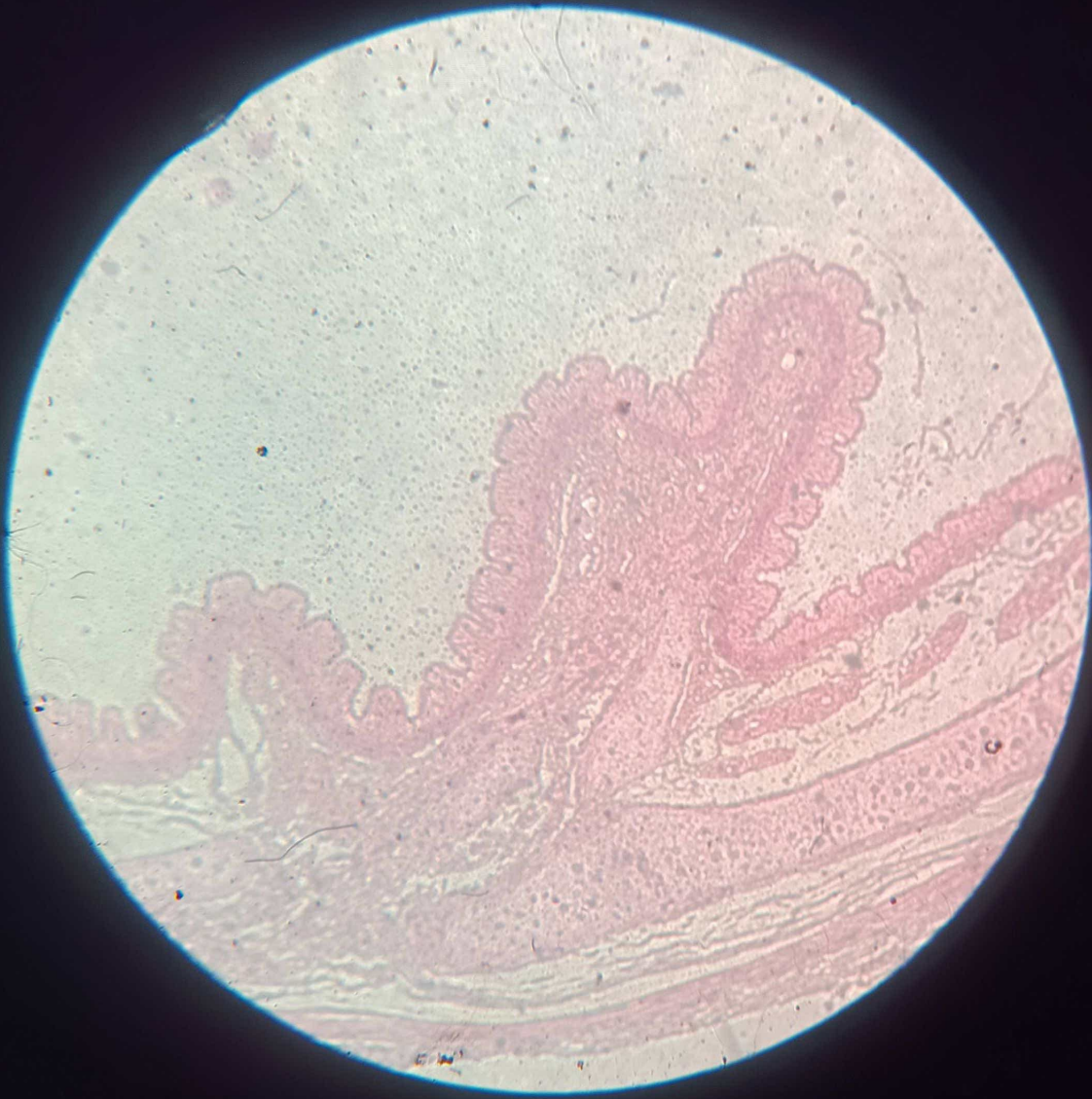

Trachea



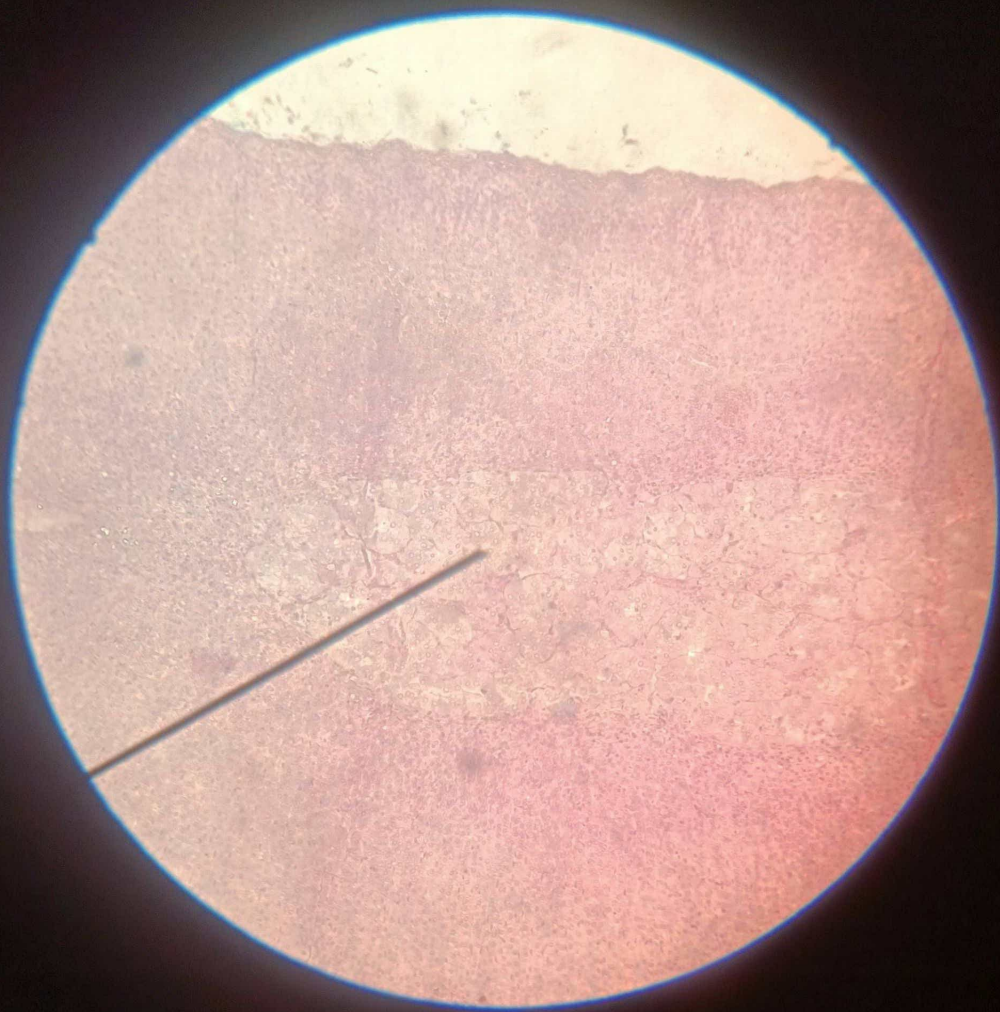

Adrenal gland



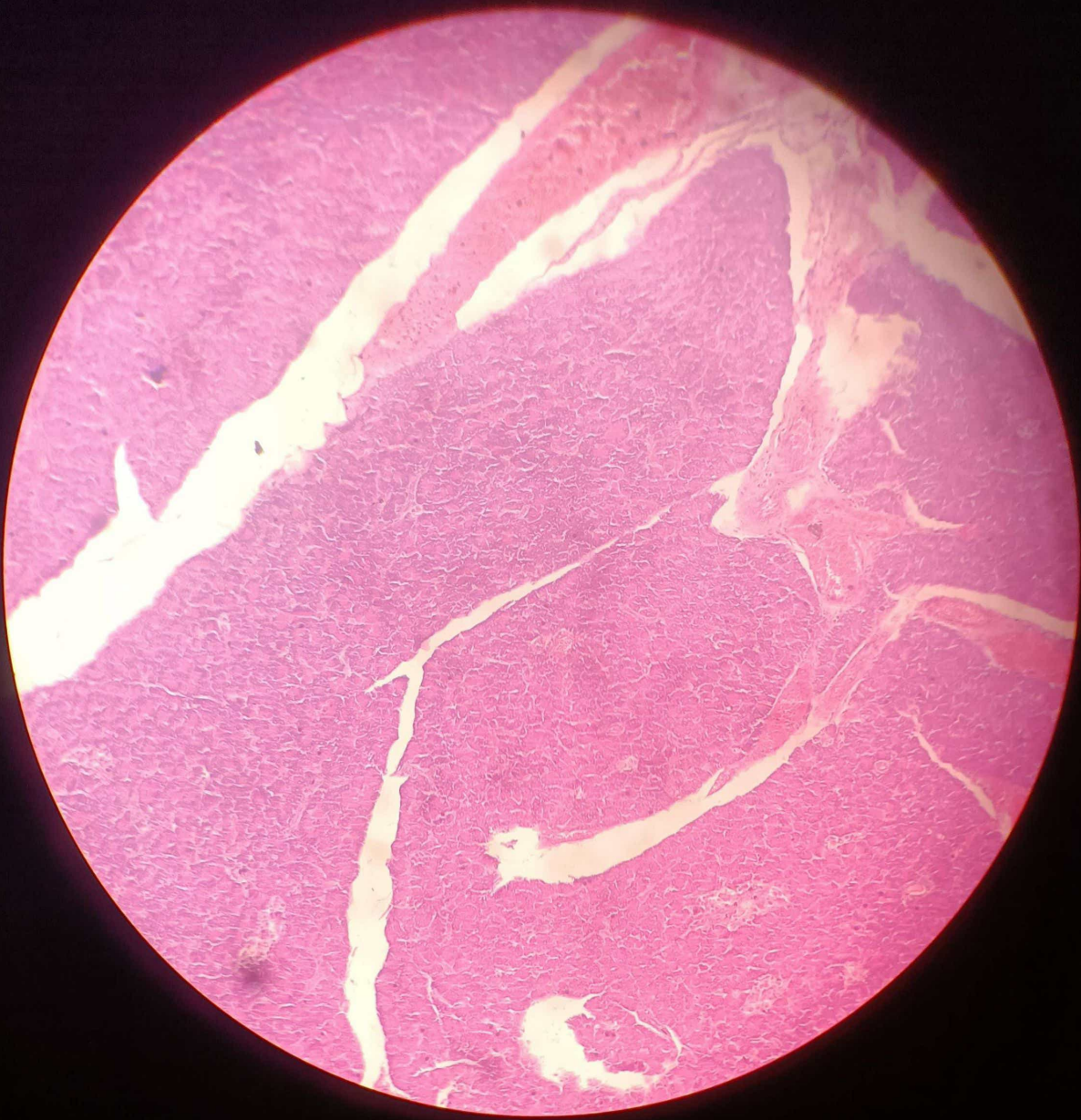

Pancreas



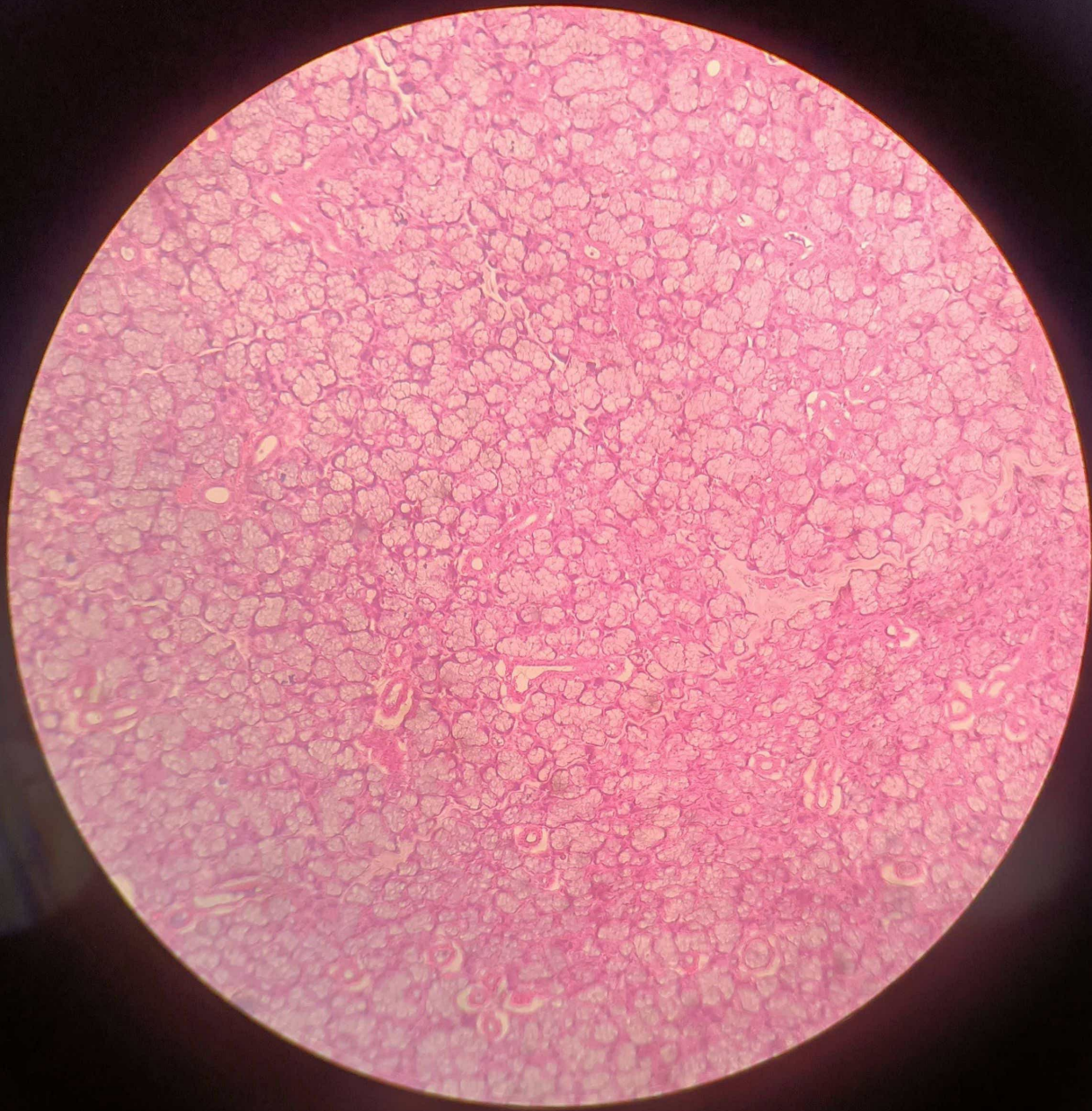

Mucous Gland



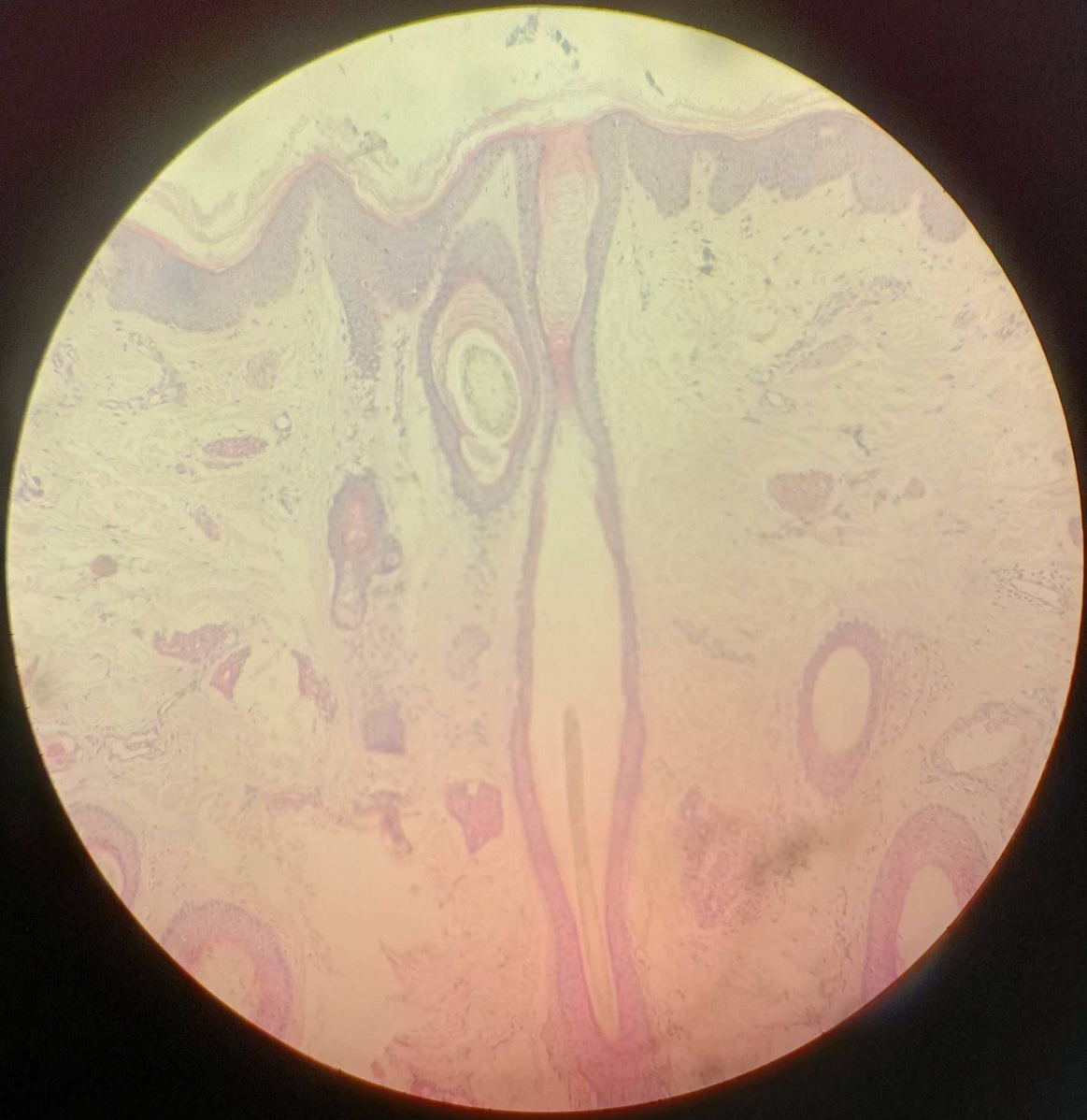

Thin Skin



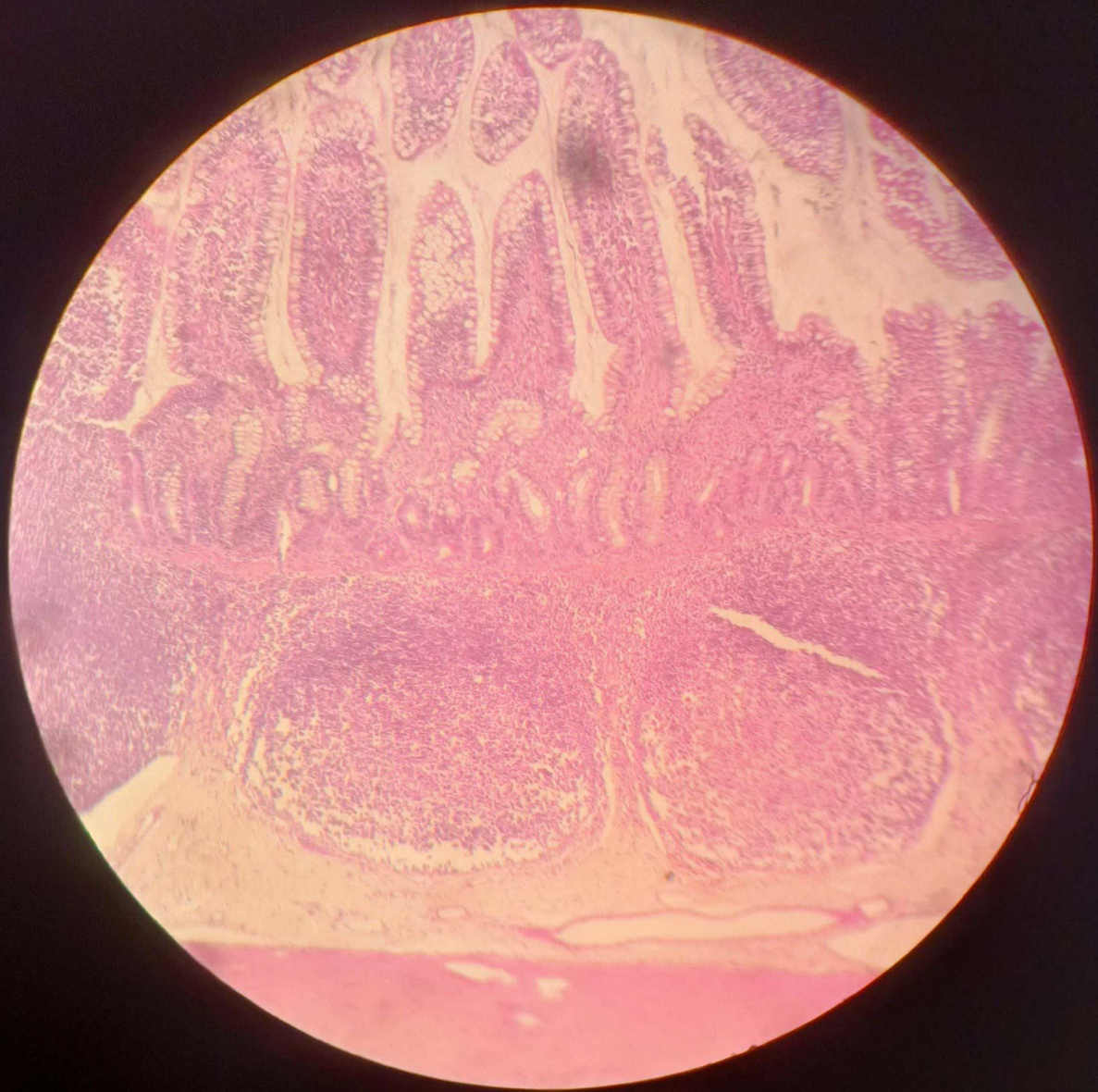

Ileum



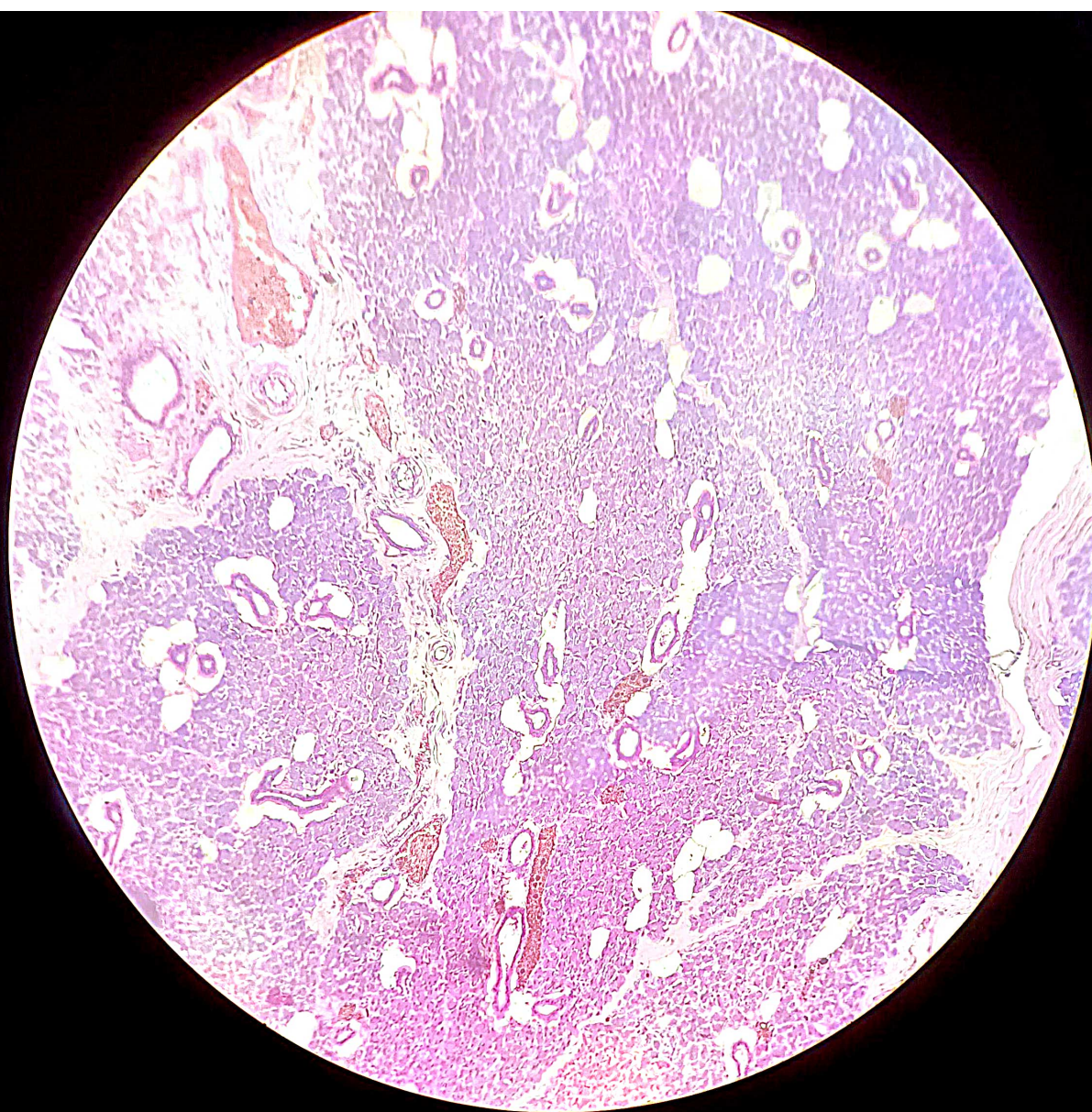

Serous Gland